# WILEY

## Pathology of Well-differentiated and Dedifferentiated Liposarcomas

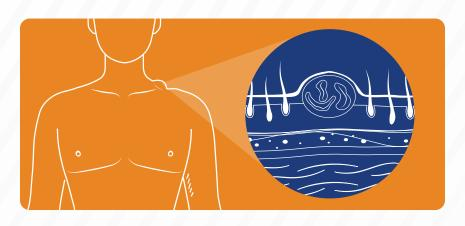

Liposarcomas constitute a heterogenous group of soft tissue tumors that arise from fat cells and exhibit varying degrees of tissue differentiation<sup>1</sup>

They occur most commonly in the deep soft tissue of the proximal extremities and retroperitoneum<sup>1,2</sup>



50%-60

They are classified into five major subtypes based on distinct histological and molecular characteristics<sup>1,3</sup>

Atypical lipomatous tumors (ALT)/well-differentiated liposarcoma (WDLPS) of all liposarcomas, middle-aged to older adults, peaks at 4<sup>th</sup> and 5<sup>th</sup> decades

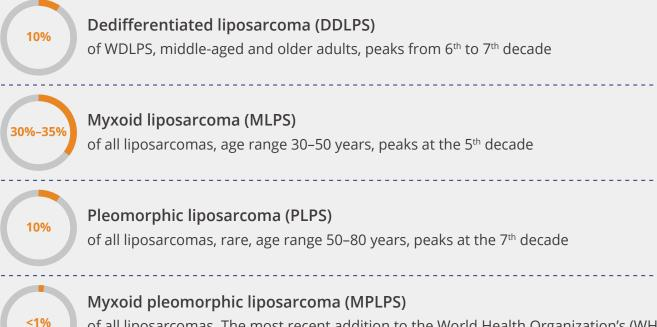

of all liposarcomas. The most recent addition to the World Health Organization's (WHO) classification of soft tissue and bone tumors, predominantly affects young adults and children

Visit https://ddl.knowledgehub.wiley.com for additional resources

## ALT/WDLPS<sup>1-3</sup>

Defined as locally aggressive mesenchymal neoplasm composed of adipocytic proliferation showing at least focal nuclear atypia in both adipocytes and stromal cells

### **Characteristic features of ALT/WDLPS**



### Histology

- Consists mainly of mature and variable-in-size adipocytes, atypical stromal cells, and a small number of scattered fat mother cells
- Similar to normal adipose tissue and mature benign lipoma tissues
- Fibrous bands and thick-walled vessels
- Atypical stromal cells within fibrous bands and perivascular
- Lipoblasts rare

## Histological variants

#### Lipoma-like

Composed of variably-sized mature adipocytes

Fibrous bands and scattered atypical stromal cells

Rare lipoblasts

#### Sclerosing

Most common in the groin and retroperitoneum

Dense fibromyxoid to fibrous stroma with fewer adipocytes

Atypical stromal cells

Rare lipoblasts

Can be confused with DDLPS in both histology and radiology

#### Inflammatory

Dense lymphocytic inflammatory infiltrate associated with mature adipocytes

Atypical stromal cells

Rare lipoblasts

#### **Rare variants**

With smooth muscle components (lipoleiomyosarcoma)

With low-grade osteosarcoma-like areas



### Cytogenetic

- Supernumerary ring chromosome and/or giant marker chromosome composed of amplified products from the chromosome 12 q13–15 region
- Gene amplification of *MDM2*, *CDK4*, *HMGA2*, *CPM*, *SAS/TSPAN31*, *DYRK2*, *YEATS4*, and others. Amplification of *MDM2* and/or *CDK4* almost always present
- 10% of WDLPS transform into DDLPS accumulating complex genomic aberrations

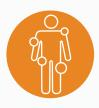

#### Location – ALT and WDLPS can be differentiated based on their location

- Vast majority in the extremities (75%), less common in retroperitoneum, spermatic cord, and head and neck
- ALT extremities, superficial trunk, and pelvis
- WDLPS retroperitoneum, mediastinum, pelvis, and spermatic cord

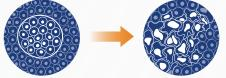

ALT/WDLPS are locally aggressive tumors that can transform into DDLPS with a higher invasive and metastatic potential

## DDLPS<sup>1-3</sup>

About 10% of ALT/WDLPS, either in the primary or recurrent stage, exhibit non-lipogenic features of variable histological grade and are classified as DDLPS

## **Characteristic features of DDLPS**



#### Histology

- A well-differentiated component may not be identifiable
- Significant intratumoral morphological variation

## **Histological variants**

- Fibrosarcoma-like Cellular, spindle cell sarcoma arranged in fascicles or herringbone pattern
- Pleomorphic Anaplastic tumor cells
- Myxofibrosarcoma-like Myxoid stroma, curvilinear vasculature

Inflammatory

Subtype composed of pleomorphic tumor often obscured by prominent neutrophilic inflammation

"Low-grade" DDLPS

Bland-appearing spindle cell component with no/rare mitoses and no necrosis

Appears similar to sclerosing WDLPS variant



#### Rare patterns of DDLPS with trans-differentiation

- Pleomorphic rhabdomyosarcoma
- Osteosarcoma
- Pleomorphic liposarcoma

Angiosarcoma

- Chondrosarcoma

- · DDLPS with meningothelial-like whorls and
- DDLPS with epithelioid morphology (resembling) carcinoma/melanoma)



bone formation

#### Cytogenetic

- Giant and ring chromosomes with amplifications in the chromosome 12 q13–15 region
- Larger and more complex gene amplifications compared to WDLPS
- MDM2 is overexpressed and amplification can be extended to other genes
- Amplification event may extend to other genes - CDK4, HMGA2, GLI1, STAT6, DDIT3
- Result in overexpression of MDM2, CDK4, HMGA2, GLI1, STAT6, and DDIT3

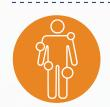

### Location





Extremities

Head and neck

Groin or spermatic cord



Immunohistochemistry combined with molecular techniques, such as fluorescent in situ hybridization and next-generation sequencing analysis, can help in the differential diagnosis of DDLPS

## Role of MDM2 in the pathogenesis and diagnosis of WDLPS and DDLPS<sup>1,4</sup>

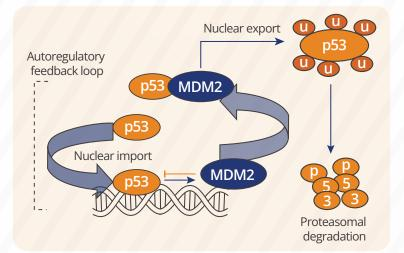

- p53 is a crucial tumor suppressor protein that regulates cell proliferation, DNA repair, and apoptosis
- The functions of p53 are defensive against cancer onset and progression
- MDM2-p53 interaction is known to negatively regulate p53 function and drive tumorigenesis
- MDM2 recruits p53 for ubiquitination and subsequent proteasomal degradation
- MDM2 amplification and overexpression promote the accumulation of DNA damage and uncontrolled cell proliferation

#### The subset of ALT/WDLPS with or without DDLPS does not harbor *MDM2* amplification

- Only CDK4
  amplification
- Only *MDM4* amplification (*MDM4* is structural homologue of *MDM2*)
- Other complex and unknown genetic aberrations

Identifying a well-differentiated adipocytic component can aid their diagnosis

#### MDM2 amplification and overexpression have been associated with other tumor types<sup>5</sup>

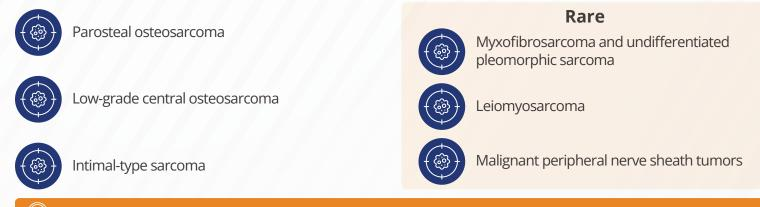

 $\supset$  MDM2 amplification/overexpression alone, therefore, cannot be used to conclusively diagnose liposarcoma

#### Key messages

- 💋 Liposarcomas encompass a group of rare malignancies among which DDLPS stands out as an aggressive subtype
- 🤣 DDLPS is a rare malignancy that transitions from an ALT to a sarcoma with a variable morphologic appearance
- DDLPS presents diagnostic challenges due to its diverse histological variants and cytogenetic features, including MDM2 amplification
- 🔗 DDLPS carries a higher risk of progression and metastasis compared to WDLPS
- Early detection and precise classification of DDLPS variants are crucial for determining appropriate treatment strategies and predicting patient outcomes

#### References

- 1. Yang, L., Chen, S., Luo, P., Yan, W., & Wang, C. (2020). Liposarcoma: Advances in cellular and molecular genetics alterations and corresponding clinical treatment. Journal of Cancer, 11(1), 100-107.
- 2. Thway, K. (2019). Well-differentiated liposarcoma and dedifferentiated liposarcoma: an updated review. In seminars in diagnostic pathology (Vol. 36, No. 2, pp. 112–121). WB Saunders.
- 3. Chebib, I., & Jo, V. Y. (2018). Application of ancillary studies in soft tissue cytology using a pattern-based approach. *Cancer Cytopathology*, *126*, 691–710.
- 4. Somaiah, N., & Tap, W. (2023). MDM2-p53 in Liposarcoma: The need for targeted therapies with novel mechanisms of action. *Cancer Treatment Reviews*, 102668.
- Dujardin, F., Binh, M. B. N., Bouvier, C., Gomez-Brouchet, A., Larousserie, F., De Muret, A., & De Pinieux, G. (2011). MDM2 and CDK4 immunohistochemistry is a valuable tool in the differential diagnosis of low-grade osteosarcomas and other primary fibro-osseous lesions of the bone. *Modern Pathology*, 24(5), 624-637.

המקורטאיז עד ועשייצומער טאנפטארנטווומא מווע עדופר אוווזמיץ ווערט-טאפטעא ופאטווא טו נוופ שטחפ. *Modern Pathology, 24*(5), 624-637.

Published by

Visit <u>https://ddl.knowledgehub.wiley.com</u> for additional resources

